

TheraGENESIS® | DermACELL AWM®

TheraGenesis to Dermacell AWM

Case performed by: *Kenny Luong, DPM, FACFAS*

CASE STUDY

Patient & Diagnosis:

- 63-year-old male with diabetes mellitus
- Necrotic infected wound plantar lateral 5th metatarsophalangeal joint (MPJ)

Previous Treatment:

- None

Wound Treatment:

- Metatarsal head resection, cancelloplasty (core out cancellous bone of metatarsal, followed by application of antibiotic impregnated ceramic down the metatarsal shaft)
- Theragenesis with vac
- Dermcell AWM

Outcome:

- Wound Closed in 15 weeks



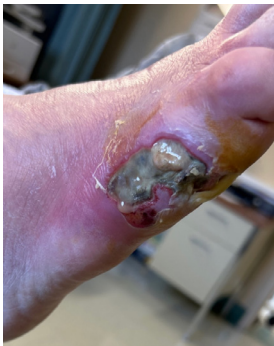

Initial Presentation



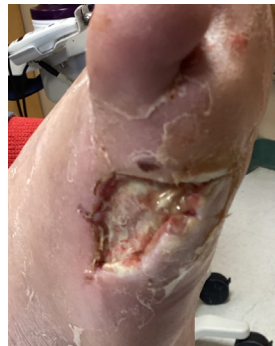

10 days post op - silicone layer removed



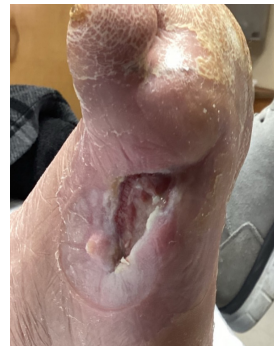

Week 6 - wound vac stopped



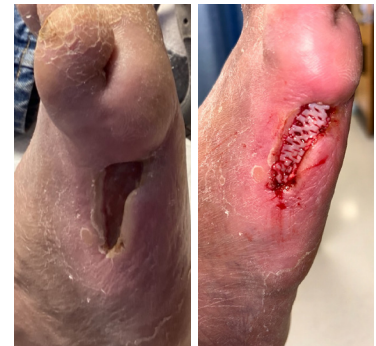

Week 7- Dermacell AWM application



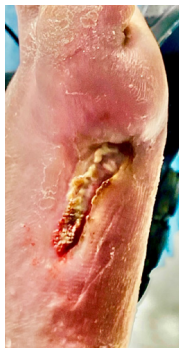

Week 9



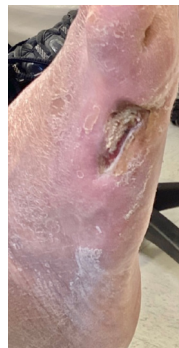

Week 10



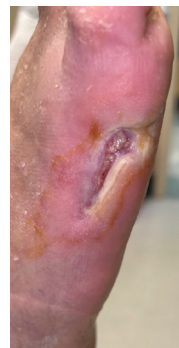

Week 12



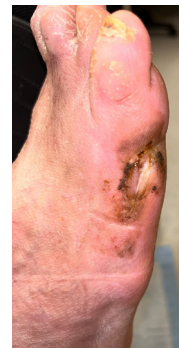

Week 13



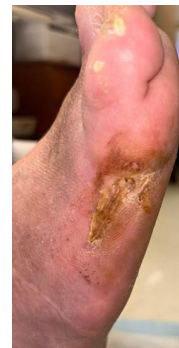

Week 15