

TheraSKIN[®]: Necrotizing Fasciitis

CASE STUDY

Patient & Diagnosis:

- 48-year-old male
- Necrotizing fasciitis wound

Previous Treatment:

- NPWT

Wound Treatment:

- One TheraSkin application

Outcome:

- Bridge to autograft



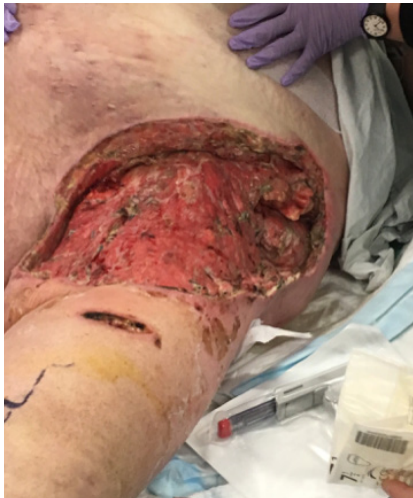

Initial Wound:
Necrotizing fasciitis wound



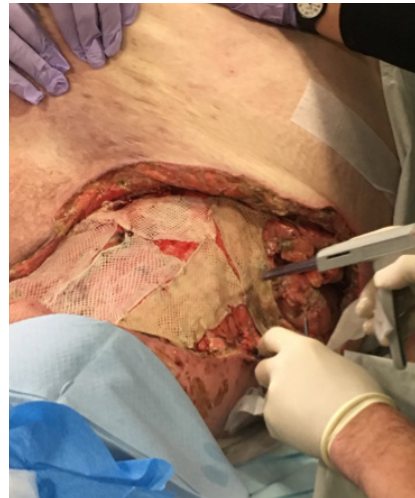

Application 1:
5 x 116 cm² TheraSkin grafts applied



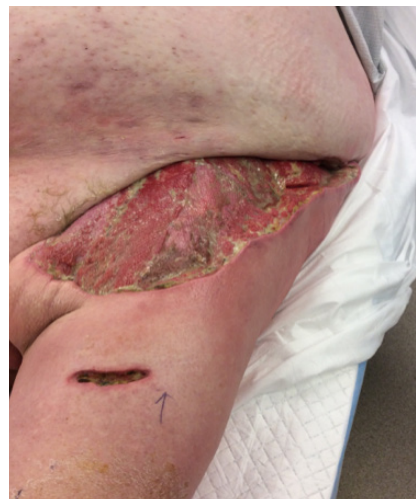

Week 2:
Significant reduction in wound size,
ready for autograft application