

# TheraSKIN<sup>®</sup>: Mohs Radiation

## CASE STUDY

### Patient & Diagnosis:

- 58-year-old male
- Exposed bone, post Mohs
- Wound present for 18 months

### Previous Treatment:

- Previously treated with amniotic product, collagen and debridement

### Wound Treatment:

- Three TheraSkin applications

### Outcome:

- Wound closed in 14 weeks



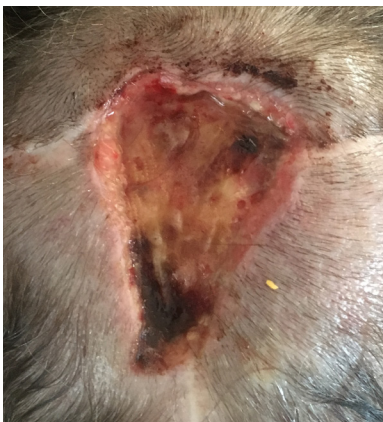

**Initial Wound:**  
Wound present for 18 months



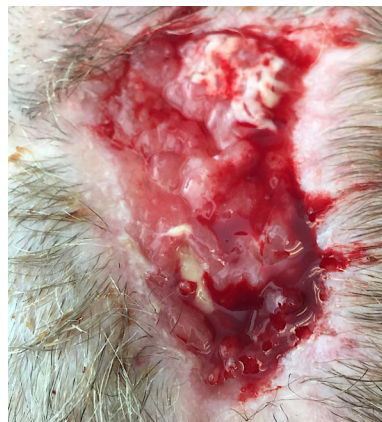

**Week 3:**  
After first TheraSkin application,  
6 sq cm decrease



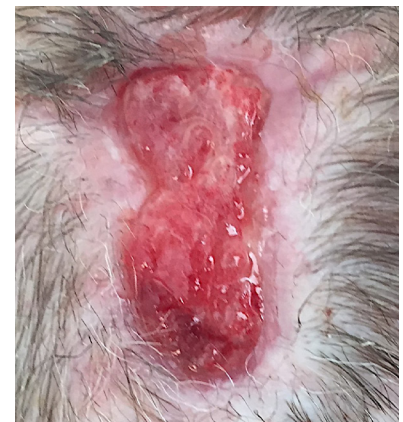

**Week 7:**  
After second TheraSkin application,  
2 sq cm decrease



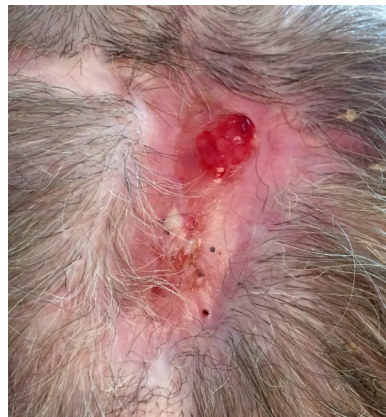

**Week 14:**  
After third TheraSkin application,  
hair growth evident



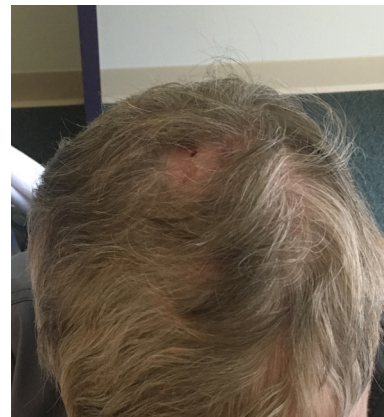

**Closure:**  
14 weeks. Office visit eight months after  
first application.