

TheraSKIN[®]: Dehisced Sternal Wound

CASE STUDY

Patient & Diagnosis:

- 61-year-old male
- Coronary artery disease, post CABG procedure

Previous Treatment:

- Wound initially treated with MIST therapy & three weeks of NPWT

Wound Treatment:

- Five TheraSkin applications

Outcome:

- Wound closed in 12 weeks



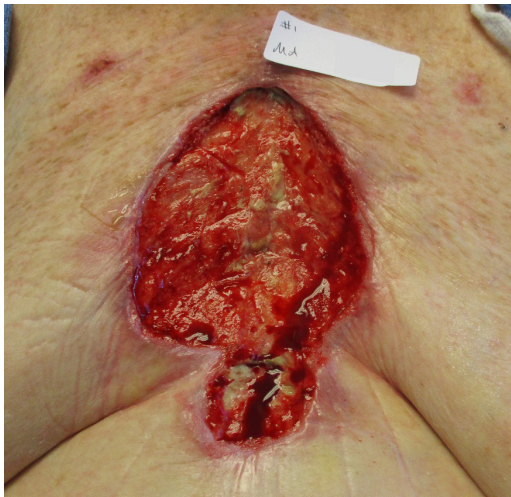

Initial Wound:
130 sq cm



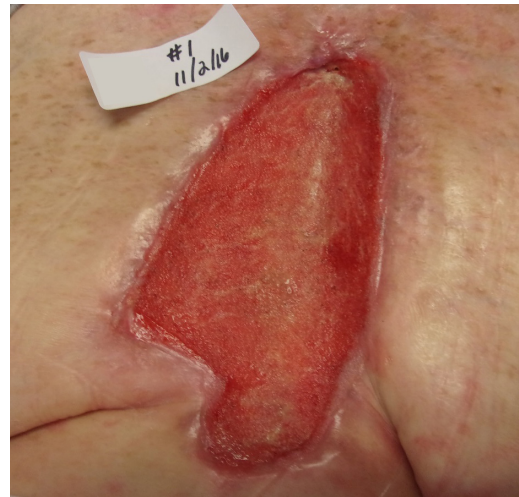

Wound prior to TheraSkin:
NPWT discontinued



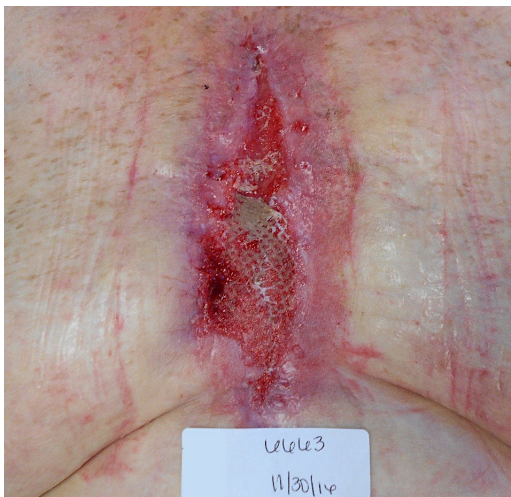

Week 4:
Just prior to third TheraSkin application



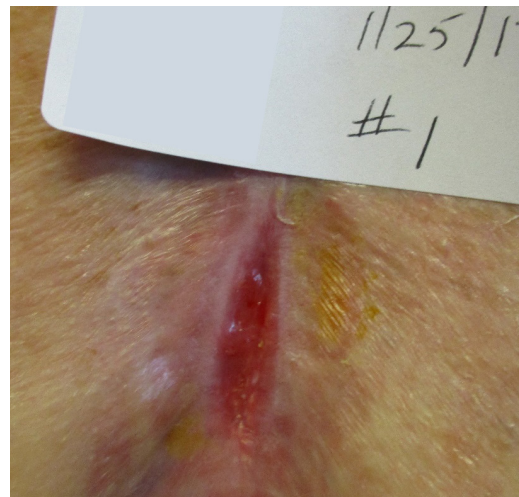

Closure:
11 weeks, wound fully closed one week later