

TheraSKIN[®]: Lower Leg Limb Salvage

CASE STUDY

Patient & Diagnosis:

- 63-year-old female
- Alcoholic who fell and was found much later with exposed bone and tendon

Previous Treatment:

- Femoral to femoral bypass

Wound Treatment:

- Five TheraSkin applications

Outcome:

- Wound virtually closed in 32 weeks



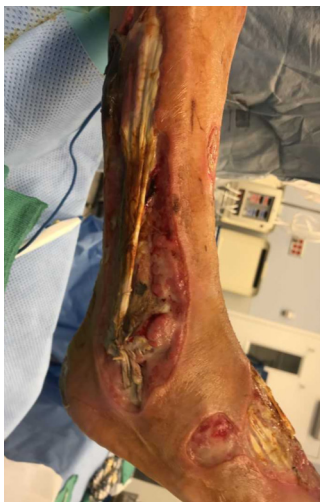

Initial Wound



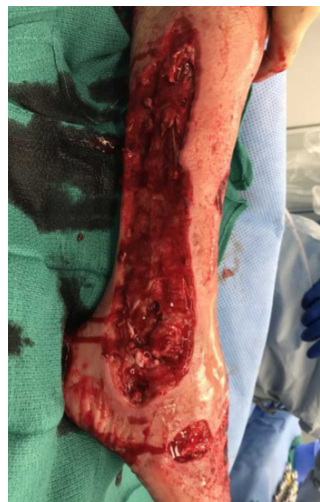

**Initial Wound:
After debridement**



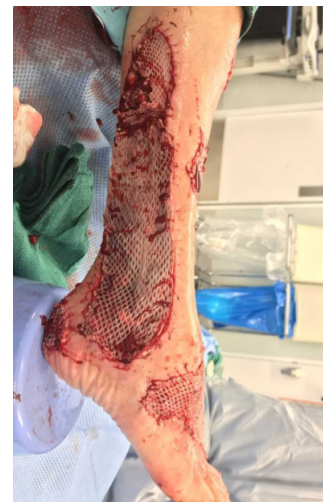

**Application 1:
First TheraSkin application**



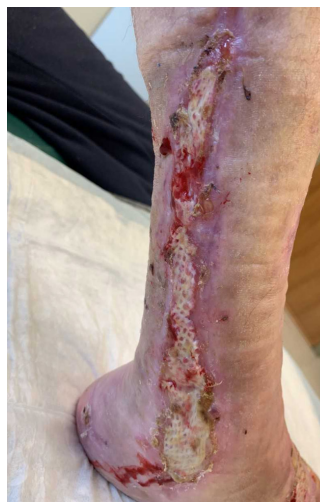

**Week 12:
After fourth TheraSkin application**



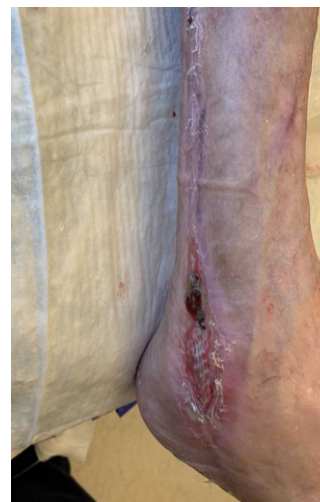

**Week 24:
Tiny bit of exposed bone**



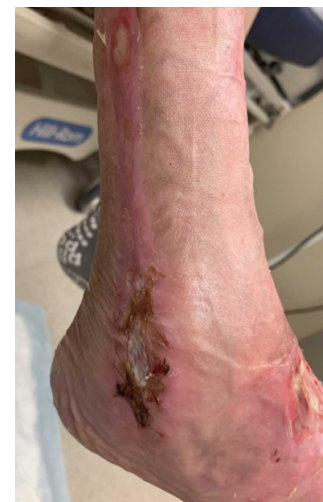

**Week 32:
Wound close to complete closure**