

TheraSKIN®: Full Thickness Burn

CASE STUDY

Patient & Diagnosis:

- 68-year-old female
- Diabetic, MS
- Full thickness burn with exposed muscle, tendon and bone

Previous Treatment:

- None

Wound Treatment:

- Three applications

Outcome:

- Wound closed in 11 weeks



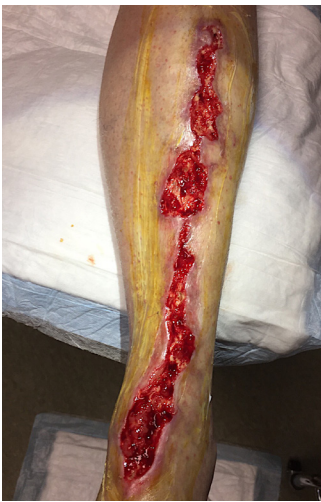

Initial Wound:
Exposed muscle, tendon & bone



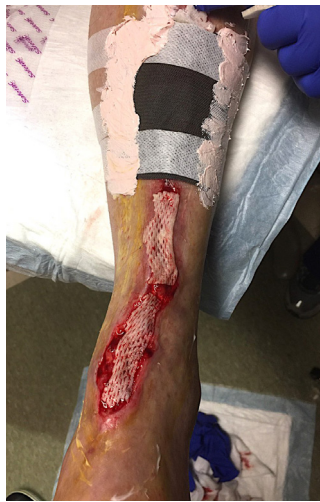

First Application



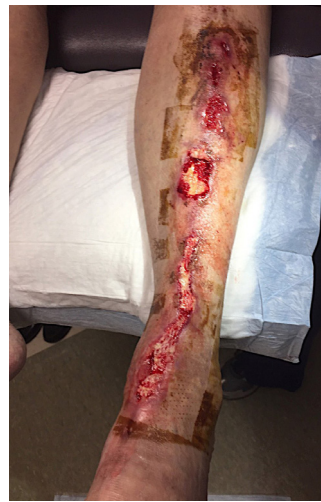

Week 3:
Two weeks post first TheraSkin application



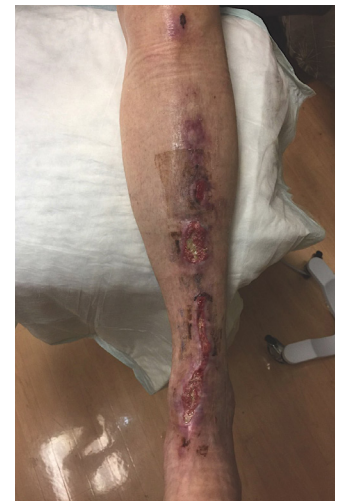

Week 4:
One week post second TheraSkin application



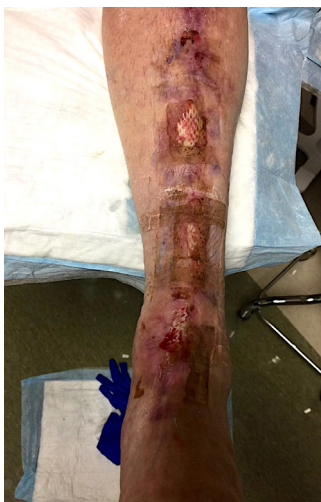

Week 6:
One week post third TheraSkin application



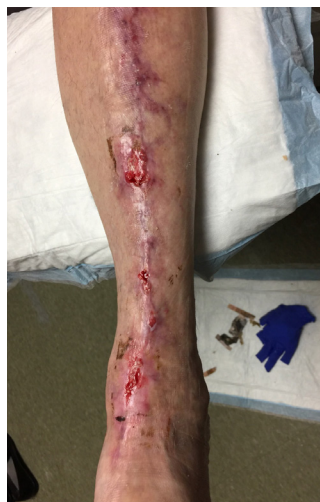

Week 7:
Two weeks post third TheraSkin application



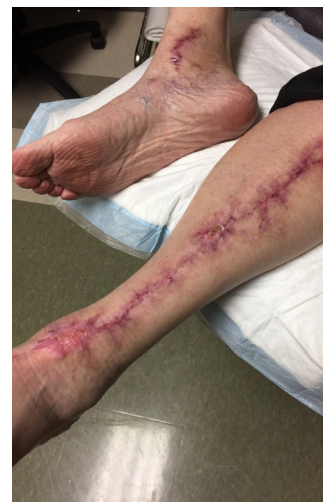

Closure:
11 weeks