

TheraSKIN[®]: DFU Toe

CASE STUDY

Patient & Diagnosis:

- 58-year-old male
- DFU wound present for over 2 months

Previous Treatment:

- None

Wound Treatment:

- 2 TheraSkin applications

Outcome:

- 2 TheraSkin graft applications
- Wound closed in 5 1/2 weeks



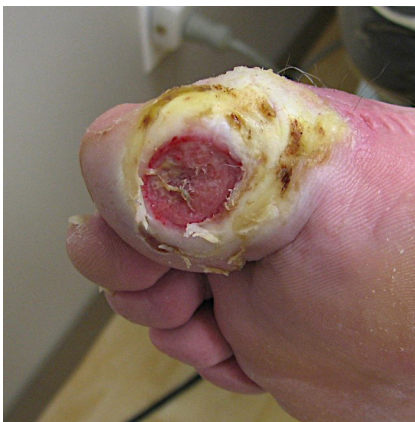

Initial Wound:
Wound present for over 2 months



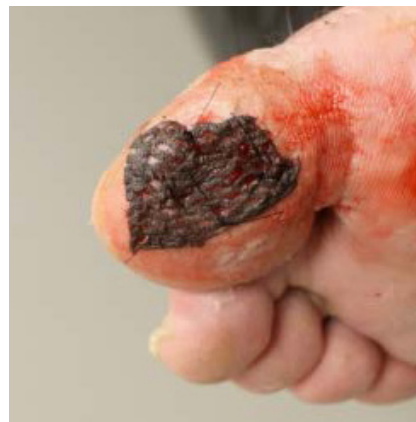

Application 1:
TheraSkin graft anchored with sutures to avoid graft movement



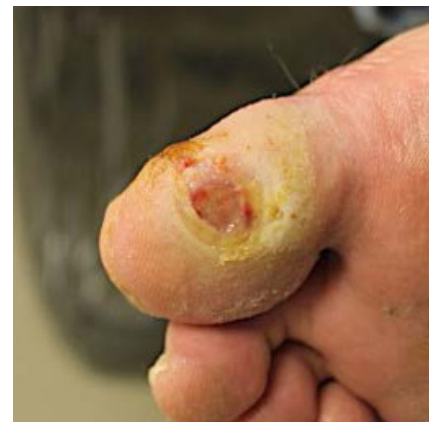

Week 2:
Office debridement, prior to 2nd TheraSkin graft application



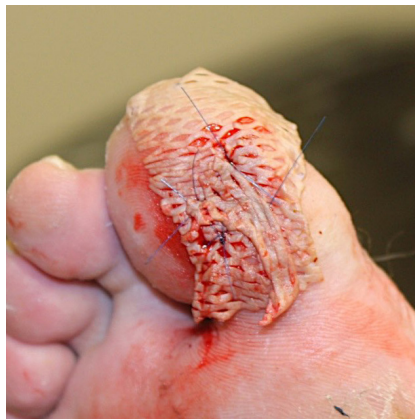

Week 2:
2nd TheraSkin graft application



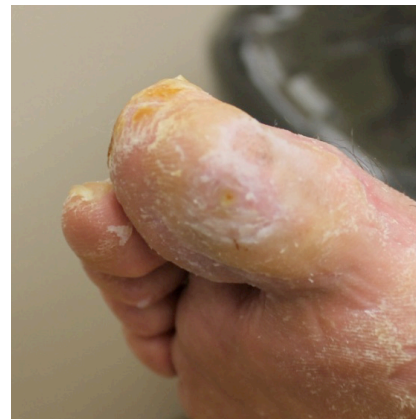

Closure:
5 1/2 weeks, toe amputation prevented